Contents lists available at ScienceDirect

Neurobiology of Aging

journal homepage: www.elsevier.com/locate/neuaging

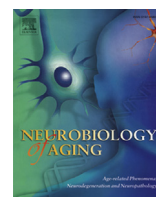

Human anterolateral entorhinal cortex volumes are associated with cognitive decline in aging prior to clinical diagnosis

Rosanna K. Olsen^{a,b,*,1}, Lok-Kin Yeung^{b,**,1,2}, Alix Noly-Gandon^a, Maria C. D'Angelo^a, Arber Kacollja^a, Victoria M. Smith^b, Jennifer D. Ryan^{a,b,c}, Morgan D. Barense^{a,b}

^a Rotman Research Institute, Baycrest Health Sciences, Toronto, Ontario

^b Department of Psychology, University of Toronto, Toronto, Ontario

^c Department of Psychiatry, University of Toronto, Toronto, Ontario

ARTICLE INFO

Article history:

Received 12 September 2016

Received in revised form 26 April 2017

Accepted 28 April 2017

Keywords:

Memory

Aging

Hippocampus

Dementia

Mild cognitive impairment

Neuroimaging

ABSTRACT

We investigated whether older adults without subjective memory complaints, but who present with cognitive decline in the laboratory, demonstrate atrophy in medial temporal lobe (MTL) subregions associated with Alzheimer's disease. Forty community-dwelling older adults were categorized based on Montreal Cognitive Assessment (MoCA) performance. Total gray/white matter, cerebrospinal fluid, and white matter hyperintensity load were quantified from whole-brain T1-weighted and fluid-attenuated inversion recovery magnetic resonance imaging scans, whereas hippocampal subfields and MTL cortical subregion volumes (CA1, dentate gyrus/CA2/3, subiculum, anterolateral and posteromedial entorhinal, perirhinal, and parahippocampal cortices) were quantified using high-resolution T2-weighted scans. Cognitive status was evaluated using standard neuropsychological assessments. No significant differences were found in the whole-brain measures. However, MTL volumetry revealed that anterolateral entorhinal cortex (alERC) volume—the same region in which Alzheimer's pathology originates—was strongly associated with MoCA performance. This is the first study to demonstrate that alERC volume is related to cognitive decline in undiagnosed community-dwelling older adults.

© 2017 Elsevier Inc. All rights reserved.

1. Introduction

Alzheimer's disease (AD) is a devastating neurodegenerative illness with widespread societal and economic consequences. Due to the progressive nature of the disease, early and effective diagnosis of AD is critical for the development and delivery of drug treatments and/or interventions. Pathologic changes in the medial temporal lobe (MTL) may occur several years before the onset of subjective memory complaints and diagnosis in the clinic (Sperling et al., 2011). The goal of the current work is to identify structural MTL measurements that indicate AD susceptibility in an ostensibly cognitively healthy community sample of older adults. Critically, in addition to the hippocampal subfields, this study investigated MTL

cortex subregions that develop AD pathology (cellular loss, tau abnormalities, and tangle pathology) at the earliest stage of the disease (Jack and Holtzman, 2013; Jack et al., 2010, 2013).

Neuropsychological testing is necessary for the diagnosis of Mild Cognitive Impairment (MCI), a condition which often progresses to AD (Petersen, 2004; Sperling et al., 2011). The Montreal Cognitive Assessment (MoCA) is a brief neuropsychological screening tool that demonstrates excellent sensitivity and specificity in detecting MCI (Markwick et al., 2012; Nasreddine et al., 2005) and predicting future conversion to AD (Julayanont et al., 2014). Older adults who performed poorly on the MoCA also exhibited cognitive impairments in memory (D'Angelo et al., 2016; Yeung et al., 2013), have shown abnormal electrophysiological signatures (Newsome et al., 2013), and demonstrated similarly impaired performance on visual discrimination tasks as MCI patients (Newsome et al., 2012). The current investigation employed detailed volumetric analyses to investigate brain atrophy associated with poor MoCA performance in a group of community-dwelling older adults who, critically, have no current subjective memory complaints and no MCI diagnosis.

Advanced AD is associated with distributed neocortical structural changes (Scahill et al., 2002; Thompson et al., 2003); however, the earliest stages of the disease are thought to develop within the

* Corresponding author at: 3560 Bathurst Street, Toronto, Ontario M6A 2E1. Tel.: 416-785-2500 ext 3509; fax: 416-785-2862.

** Corresponding author at: 630 West 168th Street, New York, NY 10032, USA. Tel.: 212-305-2046; fax: 212-342-1838.

E-mail addresses: rolsen@research.baycrest.org (R.K. Olsen), ly2143@cumc.columbia.edu (L.-K. Yeung).

¹ Equal contribution.

² Current address: Taub Institute, Columbia University Medical Center, 630 West 168th Street, P&S Box 16, New York, NY 10032.

MTL (Braak and Braak, 1991). Specific subregions of the MTL, including the entorhinal cortex (ERC; Gómez-Isla et al., 1996; Krumm et al., 2016; Whitwell et al., 2007) and the CA1 subfield of the hippocampus (Chételat et al., 2008; de Flores et al., 2015; Gerardin et al., 2009; Iglesias et al., 2015; Kerchner et al., 2012; La Joie et al., 2013; Mueller and Weiner, 2009; Mueller et al., 2010; Pluta et al., 2012; Tang et al., 2014; Yassa et al., 2010b; Yushkevich et al., 2015b), exhibit volumetric decreases in individuals with MCI. The lateral portion of ERC and the perirhinal cortex (PRC) were recently identified as primary sites of cerebral blood volume (CBV) reductions in a group of 12 humans who subsequently developed AD (Khan et al., 2014). Similar CBV reductions were observed in the corresponding regions in transgenic mouse models of AD, suggesting that the lateral ERC and the PRC are affected earliest by AD pathology (Khan et al., 2014). Asymptomatic individuals with AD genetic risk, as well as preclinical healthy participants who demonstrated evidence of cerebral amyloid, were shown to have reductions in hippocampal and MTL cortical subregions, including the ERC and medial PRC, indicating that disease-related structural atrophy can precede subjective memory complaints (Fox et al., 1996; Harrison et al., 2016; Wolk et al., 2016). However, to our knowledge, there has been no investigation of volumetric changes within the ERC subregions; here, we provide the first study to employ manual segmentation of the anterolateral ERC (alERC) and posteromedial ERC (pmERC) as distinct subregions in contrast to examining the ERC as a whole, using a segmentation protocol derived from high-resolution functional connectivity analyses of the ERC (Maass et al., 2015).

We hypothesized that older adults who reported no subjective memory impairments, as assessed by the Memory Functioning Questionnaire (Gilewski et al., 1990), but nonetheless scored below

the recommended cutoff MoCA score (<26) would have reduced volume in the MTL, specifically within the alERC, PRC, and the CA1 subfield of the hippocampus. To our knowledge, only 2 studies have examined the relationship between MoCA performance and brain volumes, and within the MTL, these studies focused on the hippocampus proper as a whole (Gupta et al., 2015; Paul et al., 2011), which develops AD pathology later than the adjacent alERC (Braak and Braak, 1991). This is the first study to address the relationship between cognitive status, as assessed by the MoCA and MTL sub-regional volumes. While the primary investigation focused on the MTL, global estimates of brain volume (total gray matter, white matter, and cerebrospinal fluid) were also investigated to determine whether cognitive decline was associated with these more global measures (Gupta et al., 2015). Finally, to rule out undetected stroke and investigate potential contributions of vascular pathology to cognitive impairment, volumetric assessment of white matter hyperintensities (WMH) was conducted (Brickman et al., 2015).

2. Material and methods

2.1. Participants

Forty community-dwelling, older adult participants (30 female; *M* age = 71.4 years, range = 59–81, *M* education = 16.3 years, range = 12–23) were recruited from participant databases at the Rotman Research Institute (RRI)/Baycrest and the University of Toronto. All participants received the MoCA (Nasreddine et al., 2005), and were selected to create 2 age-matched groups that differed solely on the basis of their MoCA score (Fig. 1). A score of 26 is the recommended threshold score for primary care physicians to provide further dementia screening (Damian et al., 2011); thus, the 2

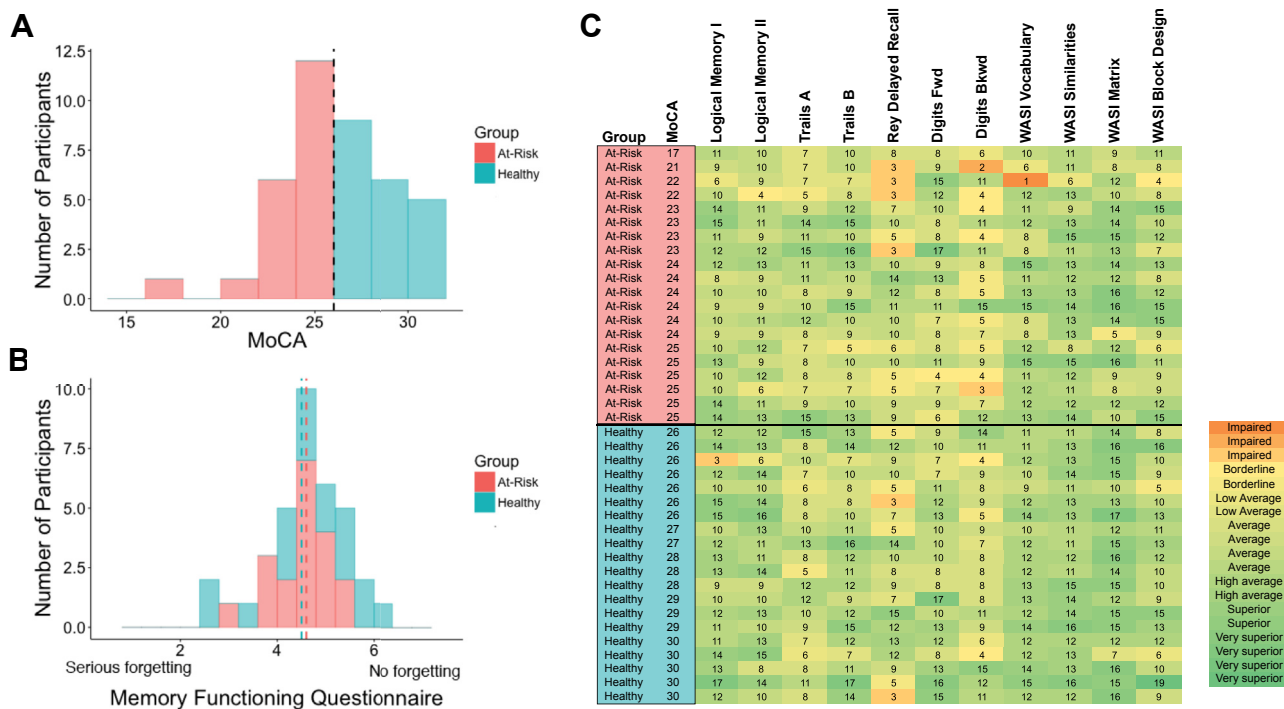

Fig. 1. Montreal Cognitive Assessment (MoCA) distribution and neuropsychological profile of current cohort. (A) Distribution of MoCA scores in the current cohort. (Black dashed line indicates the recommended MoCA cut-off score [26 points out of 30]). (B) Distribution of mean scores on the Memory Functioning Questionnaire (MFQ). Scores on the questionnaire correspond to the participants' self-reported memory concerns (using a 7-point Likert scale). The 2 groups reported similar ratings on the Memory Functioning Questionnaire (healthy: *M* = 4.6, *SD* = 1.1; at risk (AR): *M* = 4.5, *SD* = 0.6). (C) Neuropsychological-scaled scores are color coded to demonstrate that only a handful of scores (in both AR and healthy groups) fall in the impaired range (orange boxes). Scaled scores were obtained from Fastenau et al. (1999) for the Rey-Osterrieth Complex Figure test and from the published manuals for all other tests. (For interpretation of the references to color in this figure legend, the reader is referred to the Web version of this article.)

groups were defined as an “at-risk” (AR) group ($N = 20$; 17 female; M age = 72.5 years, range = 59–81, M education = 16.2 years, range = 12–22) who scored below 26 (indicating potentially pathologic cognitive impairment and risk for MCI, M score = 23.4, range = 17–25), and a “healthy” group ($N = 20$; 13 female; M age = 70.3 years, range = 63–77, M education = 16.6 years, range = 12–23) who scored 26 and above (mean score = 27.9, range = 26–30). T-tests showed no difference between the 2 groups in age, $t(38) = 1.29$, $p = 0.20$, or years of education, $t(38) = 0.51$, $p = 0.61$, but a significant difference in MoCA score, $t(38) = 7.87$, $p < 0.001$.

All participants were fluent English speakers with normal or corrected-to-normal vision and were screened for non-MRI compatible metal implants, color blindness, diabetes, neurologic disorders, stroke or brain trauma. All participants were informed about the nature of the experiment and its risks, and gave written informed consent. The Research Ethics Board of the University of Toronto and the RRI approved this research. All participants received monetary compensation for participation, following standard practices at the RRI.

2.2. Neuropsychological battery

All participants received a battery of neuropsychological tests (Osterrieth, 1944; Reitan and Wolfson, 1985; Warrington and James, 1991; Wechsler, 1999, 2009; Wechsler et al., 2008) to characterize his/her cognitive performance (Table 1). The magnitude of subjective memory complaints in everyday memory functioning was also quantified using the Memory Functioning Questionnaire (MFQ) to evaluate whether participants in either group had self-awareness of memory difficulties (Gilewski et al., 1990). The MFQ consists of 64 questions that probe frequency and seriousness of forgetting in daily life. Participants responded using a 7-point Likert scale in which lower scores were associated with frequent forgetting and serious issues with forgetting and higher scores were associated with no forgetting and no serious issues with forgetting. In the current manuscript, responses were averaged across the 64 questions.

Neuropsychological testing was completed in a separate session before the MRI scan (M interval = 3 months; $SD = 5.5$ months). Results are presented in Table 1 along with effect sizes for the group differences. Overall, both groups of participants performed in the low-average to high-average range on neuropsychological tests of delayed memory, working memory, executive function, semantic memory and visuospatial perception. However, when directly comparing the AR group to the healthy group, medium to large effects sizes on several standardized tests of delayed memory were observed. These included the Wechsler Memory Scale (WMS) Logical Memory tests (delayed recall and recognition). The AR group also demonstrated lower scores on tests of working memory (WAIS digit span), executive function (Trails A & B), and semantic memory (Wechsler Abbreviated Scale of Intelligence vocabulary). Visuospatial performance was largely intact.

Scores on the MFQ were equivalent among the groups (Fig. 1), and the scores obtained indicated that neither group self-reported significant functional memory difficulties outside of the laboratory. Although the AR individuals performed below the MoCA cut-off, these individuals did not report significant concerns about their memory, and performed, for the most part, in the average range on standard neuropsychological tests. In terms of objective memory impairments, none of the 20 individuals in the AR group scored within the impaired range on the WMS Logical Memory tests, whereas 1 of 20 participants in the healthy group scored in the impaired range on Logical Memory Immediate recall (Logical Memory I on Fig. 1). On the Rey-Osterrieth delayed recall test, 4 of the 20 participants in the AR group and 2 of the 20 in the healthy

group scored in the impaired range (see Fig. 1). Only 2 AR participants demonstrated impaired scores on executive function/short term memory (Digits Backward) and 1 was impaired on Wechsler Abbreviated Scale of Intelligence vocabulary.

While none of the participants in our group have received a diagnosis of MCI, and none of these individuals expressed significant concerns about his/her memory based on the MFQ responses, we cannot rule out the possibility that some of these individuals have declined cognitively and have poor insight, or were not forthcoming about their subjective memory concerns. It is possible that for some of the individuals in our at-risk group, information about cognitive change obtained from an informant might allow for a diagnosis of MCI (Albert et al., 2011). However, in the absence of this information, and given their relatively good performance on the objective measures of memory and cognition, we refer to this group as demonstrating a potentially pathologic cognitive impairment (based on their MoCA performance) and as at-risk for MCI.

2.3. Structural image acquisition

All neuroimaging was done on a 3T Siemens Trio scanner using a 12-channel head coil. Participants received a T1-weighted, magnetization-prepared, rapid acquisition with gradient echo image (MP-RAGE) whole-brain anatomic scan (TE/TR = 2.63 ms/2000 ms, 160 axial slices perpendicular to the AC-PC line, 256×192 acquisition matrix, voxel size = $1 \times 1 \times 1$ mm, FOV = 256 mm). The MP-RAGE scan was used to obtain the measures of brain and head size, as well as for the quantification of global gray and white matter and cerebrospinal fluid (CSF). The T1-weighted MP-RAGE scan was also used for slice placement during the acquisition of a subsequent high-resolution T2-weighted scan in an oblique-coronal plane, perpendicular to the hippocampal long axis (TE/TR = 68 ms/3000 ms, 20–28 slices depending on head size, 512×512 acquisition matrix, voxel size = $0.43 \times 0.43 \times 3$ mm, no skip, FOV = 220 mm). For the high-resolution, T2-weighted scan, the first slice was placed anterior to the collateral sulcus (CS, including the temporal pole where possible) and the last slice was placed posterior to the hippocampal tail to ensure full coverage of the entire hippocampus and MTL cortices for all participants. A whole-brain fluid-attenuated inversion recovery image (FLAIR; TE/TR = 97/9000 ms, 30–32 axial slices perpendicular to the AC-PC line, voxel size = $0.875 \times 0.875 \times 5$ mm, 212×256 acquisition matrix, FOV = 220 mm, TI = 2500 ms) was collected to check for the presence of strokes and WMH.

2.4. Global brain measure estimation using automated segmentation

Global estimates of cortical gray and cerebral white matter volume, CSF, and the estimated total intracranial volume (eTIV) were obtained using FreeSurfer (version 5.3; <http://surfer.nmr.mgh.harvard.edu/>). The eTIV was used to correct the MTL subregion and WMH volumes for head-size (as a proxy for intracranial volume; Buckner et al., 2004). The technical details of the volumetric segmentation procedures were described by Fischl et al. (2002).

WMH load was estimated using the LST toolbox, version 1.2.3 (<http://www.applied-statistics.de/lst.html>), an automated tool for the segmentation of WMH in FLAIR images (Schmidt et al., 2012), which has recently been used to evaluate WMH load in patients diagnosed with probable AD (Morgen et al., 2015). We employed the lesion growth algorithm, which operates in native space using the following steps. First, FLAIR images were bias-corrected to remove MRI field inhomogeneities; next, FLAIR images were coregistered to T1-weighted images and each tissue class (gray matter, white matter, CSF) was determined from the T1-weighted images.

Table 1
Neuropsychological battery

Test	Healthy older adults	At-risk older adults	Effect size of difference between groups (Cohen's d)	
MoCA (/30) ^c	27.9 (1.7) Normal range	23.4 (1.9) Impaired	2.49	
Visuospatial/executive (/5) ^a	4.2 (1.0)	3.7 (0.9)	0.60	
Naming (/3) ^c	3.0 (0.2)	2.4 (0.7)	1.09	
Attention (/6) ^b	5.9 (0.4)	5.3 (0.9)	0.78	
Language (/3)	2.8 (0.4)	2.4 (0.8)	0.57	
Abstraction (/2)	1.9 (0.3)	1.8 (0.6)	0.33	
Memory (/5) ^c	4.1 (1.1)	2.1 (1.4)	1.57	
Orientation (/6) ^b	6.0 (0.0)	5.8 (0.6)	0.64	
WMS-IV LM Immediate Recall Scaled Score (/20)	11.9 (2.9) 70.6%	10.9 (2.3) 58.7%	0.40	
WMS-IV LM Delayed Recall Scaled Score (/20) ^b	11.8 (2.5) 68.3%	10.0 (2.2) 50.0%	0.76	
WMS-IV LM Recognition Accuracy ^c	86% (10%)	78% (9%)	0.88	
Trails A	42.7s (11.6s) 39.2%	43.6s (15.5s) 43.1%	0.07	
Trails B ^b	79.0s (30.5s) 63.3%	102.1s (36.7s) 51.7%	0.69	
Digit Span Forward Score ^a (/16)	10.9 (2.0) 61.1%	9.6 (2.2) 44.1%	0.60	
Digit Span Backward Score ^b (/14)	7.6 (2.2) 41.5%	6.0 (2.5) 24.5%	0.65	
Rey-Osterrieth Complex Figure Copy (/32)	26.8 (5.2) 26.3%	27.3 (5.9) 30.7%	0.09	
Immediate Recall (/32)	13.0 (6.8) 43.7%	11.9 (6.6) 39.4%	0.18	
Delayed Recall (/32)	12.0 (6.6) 39.3%	9.9 (6.4) 31.1%	0.32	
WASI Vocabulary (/80) ^a	62.3 (5.3) 74.9%	56.9 (12.1) 58.4%	0.58	
WASI Similarities (/48) ^a	37.7 (3.8) 80.2%	34.9 (5.6) 70.4%	0.60	
WASI Matrix Reasoning (/32) ^c	24.8 (4.7) 84%	19.4 (7.5) 68.1%	0.86	
WASI Block Design (/71)	33.3 (15.1) 57.3%	27.8 (14.3) 52.7%	0.38	
VOSP Shape Detection (/20) (Cut-off score <15)	19.4 (0.9) Pass	19.0 (1.3) Pass	0.31	
VOSP Incomplete Letters (/20) ^b (Cut-off score <16)	19.6 (0.8) Pass	19.0 (0.8) Pass	0.70	
VOSP Dot Counting (/10) (Cut-off score <8)	9.9 (0/3) Pass	9.7 (0.5) Pass	0.42	
VOSP Position Discrimination (/20) ^a (Cut-off score <18)	19.7 (0.6) Pass	18.9 (2.1) Pass	0.54	
VOSP Number Location (/10) ^b (Cut-off score <7)	9.7 (0.7) Pass	8.6 (2.0) Pass	0.70	
VOSP Cube Analysis (/10) (Cut-off score <6)	9.7 (0.7) Pass	9.2 (1.6) Pass	0.40	
VOSP Silhouettes (/30) (Cut-off score <15)	20.2 (5.2) Pass	19.8 (5.3) Pass	0.08	
VOSP Object Decision (/20) (Cut-off score <14)	17.2 (1.9) Pass	16.4 (2.0) Pass	0.40	
VOSP Progressive Silhouettes (/20) (Cut-off score >15)	10.0 (2.6) Pass	10.4 (3.5) Pass	0.12	
Subjective memory rating (MFQ, 7-point Likert scale)	4.6 (1.1) Minimal subjective forgetting	4.5 (0.6) Minimal subjective forgetting	0.11	

Note. Mean and standard deviation are listed for each group. Maximum and cut-off scores for tests are indicated in parentheses in the left column.

Color in the right-most column corresponds to the effect size (light gray = small effect size, dark gray = medium effect size, black = large effect size).

Key: VOSP, Visual Object and Spatial Perception battery; WASI, Weschler Abbreviated Scale of Intelligence; WMS-IV LM, Wechsler Memory Scale, 4th Edition, Logical Memory subtest.

^a Indicates a trend towards significant difference between healthy and AR older adults at $p < 0.10$.

^b Indicates a significant difference at $p < 0.05$.

^c $p < 0.01$. All t-tests were two-tailed.

The distribution of FLAIR intensities for each tissue was then analyzed with the aim of detecting hyperintense outliers, indicating lesion voxels. According to their spatial location, the lesion voxels were categorized in 3 lesion belief maps (gray and white matter, CSF), which were summed into a single lesion belief map. This

initial (conservative) lesion map was set as a binary version of the GM belief map on which the default kappa threshold was applied ($k = 0.3$). Visual inspection of the lesion probability maps and their corresponding FLAIR images confirmed that the default kappa threshold was optimal for the current data. Finally, the lesion

growth algorithm refined the lesion probability map as neighboring voxels were iteratively analyzed and assigned to white matter, gray matter, or lesion until no further voxels are assigned to lesions. The result was a lesion probability map for each subject that was transformed into binary maps using a threshold of 0.5. WMH volumes were then extracted from the binary maps.

2.5. Manual segmentation of the MTL subregions

Manual segmentation was performed on the T2-weighted images, in participants' native space, on the oblique-coronal plane perpendicular to the long axis of the hippocampus (Fig. 2; in-plane resolution = 0.43×0.43 mm). A single rater (L-K. Y.), who was blind to MoCA score/group status, manually delineated 3 hippocampal subfields (CA1, a region combining dentate gyrus, CA2 and CA3 [DG/CA2/3], and subiculum), and 4 MTL cortex subregions (alERC, pmERC, PRC, and parahippocampal cortices [PHC]) in FSLview. A second rater (R. K. O.), who was also blind to MoCA score/group status, segmented the same regions to provide an index of interrater reliability (see section 2.6 below). This segmentation protocol is largely similar to the Olsen-Amaral-Palombo (OAP) protocol which has been used for previous volumetric investigations of the MTL (Olsen et al., 2009, 2013; Palombo et al., 2013; Yushkevich et al., 2015a). The OAP protocol includes 2 additional regions of

interest, which cover the anterior head and the posterior tail of the hippocampus (orange and tan regions in Fig. 2). There is currently little consensus as to how to subdivide these regions into subfields using in vivo 3 tesla MRI, which is why it has been our practice to combine them into a single region of interest, as do other high-resolution protocols (e.g., see Schlichting & Preston protocol in Yushkevich et al., 2015a). Because the hippocampal subfields within these regions are not segmented into subregions, these regions were excluded from further analysis. The segmentation of the hippocampal subfields followed published anatomic atlases (Amaral and Insausti, 1990; Duvernoy, 2005). The segmentation of the MTL cortices followed the protocol of Insausti et al., for the ERC and PRC, and the protocol of Pruessner et al., for the PHC (Insausti et al., 1998; Pruessner et al., 2002). The lateral boundaries of the ERC and PRC were based on definitions established by Insausti et al. (1998). Specifically, when the CS was "shallow" (depth < 1 cm), the lateral extent of the ERC is drawn to the fundus of the CS (see Fig. 8 in Insausti et al., 1998) and the lateral boundary of the PRC is drawn to the midpoint between the lateral edge of the CS and the medial edge of the occipitotemporal sulcus. When the CS depth is "regular" (depth between 1 and 1.5 cm), the boundary between the ERC and PRC is drawn at the midpoint of the medial bank of the CS and the lateral PRC border is drawn at the lateral edge of the CS (see yellow-outlined slice in Fig. 2). Finally, when the CS is "deep" (depth

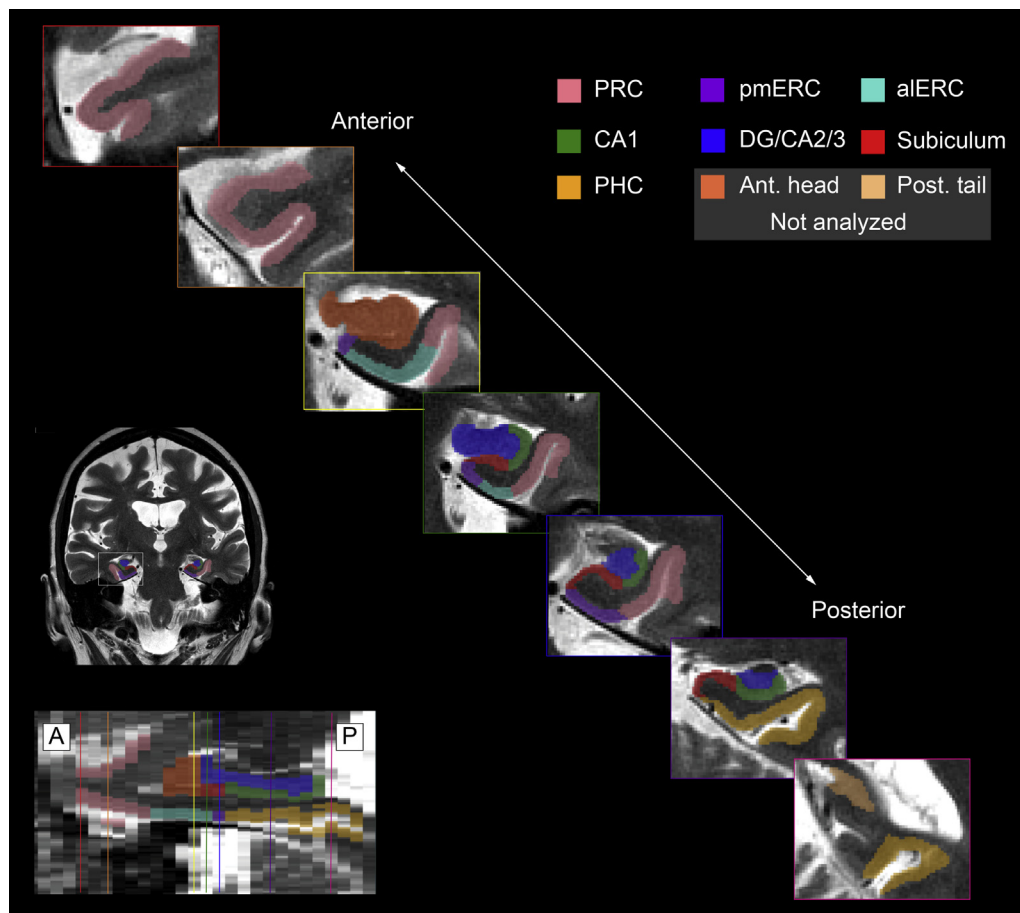

Fig. 2. Schematic depiction of the modified OAP segmentation protocol used in this study. Figure shows coronal slices, spanning the anterior-posterior axis of the MTL. Slices depict the manual segmentation protocol used in the current study and regions of interest depict each of the 7 regions (3 hippocampal subfields and 4 MTL cortex subregions) that were compared across groups. Note that the segmentation of the hippocampal subfields and the PRC and PHCs is the same protocol used in previous work (Olsen et al., 2013). The boundaries of PRC follow the depth rules defined by Insausti et al. (1998). The segmentation of ERC into anterolateral and posteromedial segments was adapted from the protocol of Maass et al. (2015). Abbreviations: alERC, anterolateral entorhinal cortex; MTL, medial temporal lobe; PHC, parahippocampal cortex; pmERC, posteromedial entorhinal cortex; PRC, perirhinal cortex.

≥ 1.5 cm), the ERC and PRC boundary is defined by the medial edge of the CS and the lateral border of the PRC is at the midpoint between the fundus and the lateral edge of the CS (see green and blue outlined slices in Fig. 2).

The subdivision of the ERC into aERC and pmERC was adapted from the protocol of Maass et al., which was derived from the functional connectivity among the ERC, PRC and PHC (Maass et al., 2015). The protocol we used to define the entorhinal subregions was altered slightly to accommodate the thicker slices used in the current study. Also, unlike the protocol used by Maass et al., the lateral boundary of the aERC corresponds to the ERC definitions as defined by Insausti et al. (1998). We note that the lateral boundary of the aERC and pmERC regions here extend into the CS when the depth of the CS is “shallow” (depth < 1 cm) or “regular” (depth between 1 and 1.5 cm), which means that the ERC subregions defined here overlap with the transentorhinal region defined by Braak (Braak and Braak, 1991, 1992) and also with the medial PRC regions used in the literature (Krumm et al., 2016; Wolk et al., 2016).

The division between the aERC and pmERC is as follows: at the most anterior aspect of the ERC (before the appearance of the hippocampus), only aERC is present (Fig. 3, slice 2). According to Maass et al., pmERC first appears approximately 2 mm after the first appearance of the hippocampal head and the aERC–pmERC border occurs at the uncus notch (UN; sometimes referred to as the tentorial notch; see Ding and Van Hoesen, 2015). The UN is an indentation formed mechanically by the free edge of the tentorium cerebelli (we refer the reader to Kivisaari et al., 2013, Figure 19.5 for an excellent visual depiction of this landmark). Accordingly,

because the T2 scans used in the current study were 3 -mm thick in the anterior to posterior dimension, we designated the first slice of the pmERC on the first (most anterior) slice that contains hippocampal head (Fig. 3, slice 3). On this slice, the pmERC is drawn from the most medial point of the gyrus ambiens ventrally to the UN. Moving posteriorly, the boundary between the pmERC and aERC moves ventrally. When the shape of the lateral hippocampal head demonstrates a body-like structure (i.e., the CA1 subfield demonstrates a C-shape as in the body), the hippocampal subfields are segmented and the pmERC covers the medial one-third of the ERC (Fig. 3, slice 5). Moving posteriorly, at slices located at two-thirds of the anterior-posterior extent of the hippocampal head, aERC and pmERC are approximately equivalent in size (see Fig. 2, slice outlined in green and Fig. 3, slice 6). At the level of the uncus apex (UA; see Fig. 1 of Poppenk et al., 2013), the boundary between the aERC and pmERC is drawn closer to the boundary between the ERC and PRC, such that the pmERC covers the medial three-fourth of the ERC and the aERC covers the lateral one-fourth of ERC. Note that depending on the neuroanatomy of the participant and/or slice placement of the image, the UA itself might not be visualized (see Fig. 3, slices 7 and 8). In this case, the last slice that contains uncus tissue will determine the placement of this final pmERC/aERC border, in which pmERC covers the medial three-fourth of the ERC and the aERC covers the lateral one-fourth of ERC. Finally, on the last ERC slice, which occurs just posterior to the last slice of the UA (i.e., moving anterior to posterior, this is the first slice on which the UA and/or gyrus intralimbicus is no longer visualized), only pmERC is present (see blue outlined slice in Fig. 2 and slice 8 in Fig. 3).

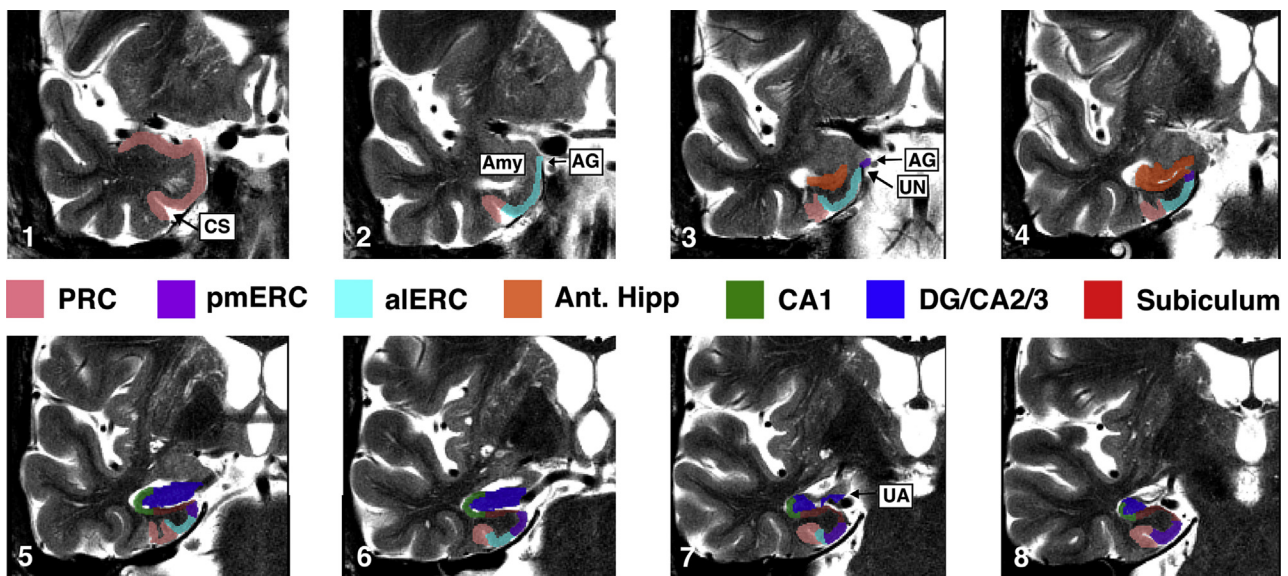

Fig. 3. Segmentation protocol of ERC subregions with landmarks labeled. These slices depict the boundaries between the aERC and pmERC in relation to surrounding MTL landmarks and CS variation. Slice 1 depicts the MTL cortex anterior to the frontotemporal junction, which contains the PRC. In slice 2, the amygdala (Amy) and the frontotemporal junction are present and only the aERC is segmented. The dorsal/medial border of the aERC is drawn to the midpoint (usually the most medial section) of the gyrus ambiens (AG). The ventral/lateral aERC boundary is determined by the “depth” rules of Insausti et al. (1998). In slice 2, the depth of the collateral sulcus is “regular” and the aERC–PRC boundary is half-way up the medial bank of the collateral sulcus (CS). In slice 3, the hippocampal head is present, but it is “enclosed” in the white matter so that the ERC does not connect to the hippocampal head. The dorsal/medial boundary of the pmERC is drawn from the most medial point of the AG and the ventral/lateral boundary is drawn to the uncus notch (UN). The ventral/lateral boundary of the aERC is drawn to the fundus of the CS on this slice because the CS is “shallow.” Note that the CS is bifurcated in slices 3–5, and the lateral boundary of PRC is drawn to the fundus of the more lateral CS. In slice 4, the subiculum in hippocampal head is now continuous with the parahippocampal gyrus and the ventral/lateral border of the pmERC is slightly inferior to the position on the previous slice and will continue to shift ventrolaterally on subsequent slices (slices 4 and 5). In slice 5, the C-shape structure within the “body-like” portion of the hippocampal head (formed by the CA1 subfield) can be visualized. On this slice, the boundary between the hippocampal head and pmERC falls at the “elbow” where the most superiomedial section of the parahippocampal gyrus meets the subiculum and covers the medial one-third of the ERC. As described by Maass et al., the pmERC and aERC are approximately equal in size at the slice located at two-thirds of the anterior-posterior extent of the hippocampal head (slice 6). Slice 7 is located just anterior to the uncus apex (UA; uncus is still visible medially) and the uncus is absent in Slice 8. At the level of the UA (UA falls slightly posterior to slice 7), the boundary between the aERC and pmERC is drawn closer to the boundary between the ERC and PRC, such that the pmERC covers the medial three-fourth of the ERC and the aERC covers the lateral one-fourth of ERC. In slice 8, which occurs just posterior to the last slice of the UA (the UA and/or gyrus intralimbicus is no longer visualized), only pmERC is present. Abbreviations: AG, gyrus ambiens; aERC, anterolateral entorhinal cortex; CS, collateral sulcus; pmERC, posteromedial entorhinal cortex; PRC, perirhinal cortex; UA, uncus apex; UN, uncus notch.

2.6. MTL manual segmentation reliability

Intra-rater reliability was established by comparing segmentation of 5 randomly selected scans, completed by the same rater (L-K. Y.) after a delay of 1–4 months. Inter-rater reliability was evaluated by comparing the segmentation of 5 randomly selected scans by a second rater (R. K. O) to the original segmentations performed by L-K. Y. Reliability was assessed using the intraclass correlation coefficient (ICC, which evaluates volume reliability) and the Dice metric (which also takes spatial overlap into account), computed separately for each region in each hemisphere (Dice, 1945; Shrout and Fleiss, 1979).

ICC (3,k) was computed for intra-rater reliability (consistency) and ICC (2,k) was computed for inter-rater reliability (agreement). Dice was derived using the formula $2^*(\text{intersecting region})/(\text{original segmentation} + \text{repeat segmentation})$; a Dice overlap metric of 0 represents no overlap, whereas a metric of 1 represents perfect overlap. Intra-rater and inter-rater reliability results (Table 2) were comparable to reliability values reported in the literature for manual segmentation of hippocampal subfields and MTL cortices (Wisse et al., 2012; Yushkevich et al., 2015b) and are consistent with our previous work (Olsen et al., 2013; Palombo et al., 2013).

2.7. Statistics

Group differences were evaluated with t-tests and repeated-measures ANOVAs in SPSS (version 23; IBM SPSS Statistics for Windows). Given the extensive literature reporting volume reductions in these regions as a function of AD severity (Adachi et al., 2003; Kerchner et al., 2010, 2012; La Joie et al., 2013; Mueller and Weiner, 2009; Mueller et al., 2007, 2010; Pluta et al., 2012; Wisse et al., 2014; Yassa et al., 2010b), and our previous work on a similar group of individuals who demonstrated neural and behavioral impairments (D'Angelo et al., 2016; Newsome et al., 2012, 2013; Yeung et al., 2013), we had strong a priori hypotheses that brain volumes would be smaller in the AR group; thus, one-tailed tests were used when comparing both global and MTL regions. The 3 hippocampal subfields and 4 MTL cortical subregions were entered into a single ANOVA model to test for main effects of group and group by region interactions; significant interactions were followed up with independent t-tests. A second model, which included age as a covariate, was also run to control for small (nonsignificant) age differences between groups. The Holm-Bonferroni method was used to control familywise error rate when performing multiple comparisons. While primary analyses focused on the relationship between MTL volumes and cognitive status by treating MoCA performance as a categorical variable (i.e., pass/fail), supplementary analyses examined the nature of this

underlying relationship between MTL volumes and MoCA score treated as a continuous variable. To characterize the relationship between brain volume and cognitive performance on the MoCA, bivariate correlations were calculated between MoCA and the volume of brain regions that demonstrated medium to large group differences (effect size measured using Cohen's *d*).

3. Results

3.1. Global neuroimaging measurements

Estimates of eTIV, cortical gray matter volume, cerebral white matter volume, and CSF were compared for each group. No significant group differences were observed for the eTIV, cortical gray matter and CSF volume measures, and only a marginal difference was observed for cerebral white matter (Supplementary Table 1; $ps > 0.08$). WMH volume for each group was also examined and a marginal group difference was observed ($t(38) = 1.48, p = 0.08$). Visual examination of the FLAIR images ruled out the presence of previously undetected stroke.

3.2. Group differences in MTL subregion volumes

A repeated-measures ANOVA was performed with brain region as a within-subjects factor, and group [AR, healthy] as a between-subject factor. Initial exploration of the data revealed no significant group \times hemisphere interactions; consequently, the reported analyses were run on left and right hemispheres averaged. Mauchly's test indicated that the assumption of sphericity had been violated for the effect of brain region ($\chi^2(2) = 279.52, p < 0.001$). Therefore, degrees of freedom were corrected using Greenhouse-Geisser estimates of sphericity ($\epsilon = 0.30$).

There were significant main effects of brain region, $F(6,228) = 404.27, p < 0.001, \eta^2 = 0.91$, and group, $F(1,38) = 6.19, p = 0.02, \eta^2 = 0.14$, and a marginal brain region \times group interaction, $F(6,228) = 2.57, p = 0.09, \eta^2 = 0.06$. When age was added to the statistical model as a covariate, there was still a significant effect of brain region: $F(6,222) = 4.70, p = 0.016, \eta^2 = 0.11$, a significant effect of group ($1,37) = 4.51, p = 0.04, \eta^2 = 0.11$, and a nonsignificant brain region \times group interaction, $F(6,222) = 2.30, p = 0.11, \eta^2 = 0.06$.

The mean volumes (and SD, in mm^3) of each of the 3 hippocampal subfields and 4 MTL cortex subregions, in the AR and healthy groups are listed in Supplementary Table 2; boxplots for each region are plotted in Fig. 4. Follow-up independent samples t-tests showed that only the aERC region was significantly larger in the healthy versus the AR group ($t(38) = 3.37, p = 0.001$), when accounting for multiple comparisons. The CA1 subfield ($t(38) = 2.40, p = 0.01$), the PRC ($t(38) = 2.04, p = 0.02$) also showed group differences; however, these effects did not survive correction for multiple comparisons.

3.3. Relationship between overall MoCA performance and MTL volumes across participants

The primary analyses reported above examined volumes according to cognitive status, specified as a categorical variable (i.e., comparing the healthy and AR groups). Supplementary analyses were conducted on regions that demonstrated medium to large effect sizes in the primary analyses to illustrate the underlying profile of volume differences across the entire cohort as a function of MoCA score. To evaluate the nature of the relationship between structural atrophy in the MTL subregions and MoCA performance, linear regressions between MoCA score and MTL volumes were conducted (see Supplementary Fig. 1), and positive linear relationships between MTL volumes and MoCA score across the entire

Table 2
Reliability measurements

Subregion	Intra-rater: Dice		Intra-rater ICC		Inter-rater: Dice		Inter-rater: ICC	
	Left	Right	Left	Right	Left	Right	Left	Right
CA1	0.88	0.87	0.94	0.95	0.74	0.66	0.92	0.91
Subiculum	0.85	0.84	0.89	0.88	0.67	0.66	0.81	0.85
DG/CA2/3	0.91	0.90	0.94	0.99	0.75	0.73	0.91	0.96
aERC	0.86	0.85	0.96	0.86	0.72	0.73	0.87	0.71
pmERC	0.82	0.80	0.90	0.86	0.59	0.64	0.95	0.80
PRC	0.87	0.89	0.98	0.91	0.74	0.76	0.98	0.99
PHC	0.86	0.84	0.89	0.95	0.71	0.77	0.86	0.96

Note. Dice was computed for both intra- and inter-rater agreement. ICC (3k) was calculated for intra-rater and ICC (2,k) was computed for inter-rater reliability. Key: aERC, anterolateral entorhinal cortex; ICC, intraclass correlation coefficient; PHC, parahippocampal cortex; pmERC, posteromedial ERC; PRC, perirhinal cortex.

cohort were observed, even when age was added to the regression models.

4. Discussion

We investigated MTL subregion volumes associated with cognitive decline in an ostensibly cognitively healthy older adult

group. These undiagnosed individuals reported no subjective memory complaints as assessed by the MFQ but nonetheless scored below the recommended MoCA threshold, indicating that these individuals were at risk for developing dementia. Compared to the healthy group, our primary analyses found a significant volume reduction for the AR group in the aIERC, a region implicated in the early stages of AD. The significant positive relationship between

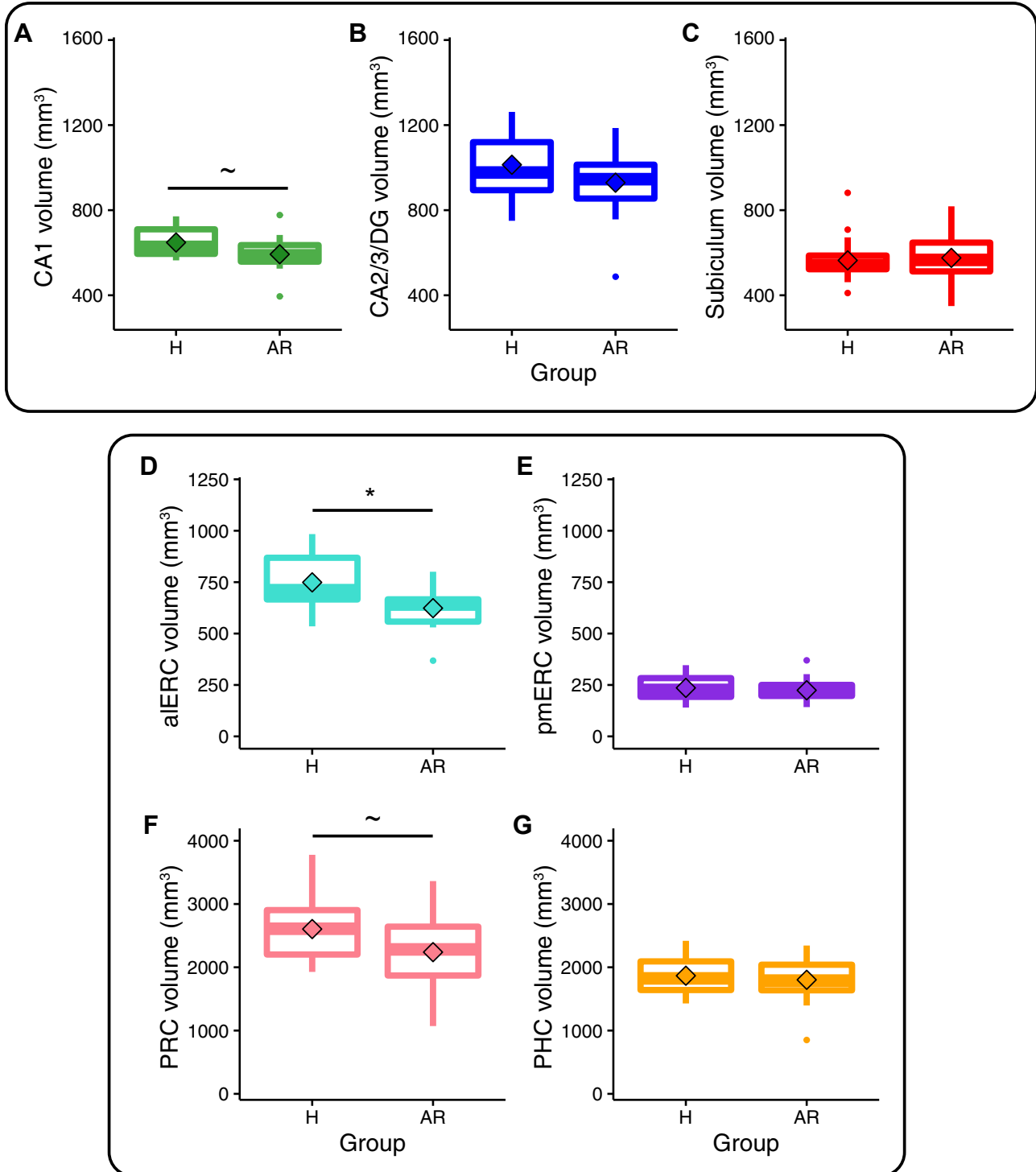

Fig. 4. Hippocampal subfields and MTL cortical volumes. Box plots, plotted separately for healthy (H) and at-risk (AR) participants, for the hippocampal subfields (upper panel, A–C) and MTL cortical subregions (lower panel, D–G). ~ Indicates a significant difference at $p < 0.05$ (does not survive multiple comparisons), * $p < 0.01$. Abbreviations: aIERC, anterolateral entorhinal cortex; MTL, medial temporal lobe; PHC, parahippocampal cortex; pmERC, posteromedial entorhinal cortex; PRC, perirhinal cortex.

aLERC volume and MoCA score was also observed in our supplementary analyses when MoCA was treated as a continuous, rather than a categorical variable, and when controlling for the effect of age. These results are important and novel for 2 reasons.

First, to our knowledge, this is the first study to employ segmentation of the aLERC as a distinct region from the ERC as a whole, and thus we provide novel findings that link aLERC volume to cognitive impairment. Combined with recent research suggesting that AD pathology originates from the lateral ERC (Khan et al., 2014), the extensive body of work which has shown overall volume reductions in the ERC as a function of MCI or AD status (Augustinack et al., 2012; Bobinski et al., 1999; Du et al., 2001, 2003; Fennema-Notestine et al., 2009; Fjell et al., 2014; Fujishima et al., 2014; Juottonen et al., 1998; Kerchner et al., 2013; Killiany et al., 2002; McDonald et al., 2009; Pennanen et al., 2004; Wisse et al., 2014), and work in healthy older adults which has indicated ERC-hippocampal structural connectivity is related to cognitive status (Yassa et al., 2010a); we propose that low aLERC volume may be an early biomarker for AD risk.

While the MoCA results and selective aLERC volume reductions in our AR group suggest that these individuals may have incipient AD pathology, despite the fact that they have not been diagnosed with MCI or even reported a serious cognitive concern. A particularly striking aspect of these findings is that the individuals in the AR group for the most part scored in the average range on standard neuropsychological tests, including those probing episodic memory (Fig. 1). Furthermore, participants did not report being worried about changes in their memory, although it is possible that some participants could have poor insight or were not forthcoming about experiencing cognitive changes. In future studies, we would like to examine these individuals for the presence of AD biomarkers such as amyloid-beta (or tau) in the CSF, using amyloid/tau PET tracers, and/or a formal neuropsychological diagnosis with longitudinal follow-up. These prospective/longitudinal studies are necessary to determine whether aLERC volume is a sensitive and specific marker for AD.

Second, this is the first study to directly show that lower MoCA scores are related to volumes in specific MTL subregions that are affected in AD. While the MoCA has been shown to have a high specificity and selectivity for cognitive impairment, only 2 studies have previously examined the relationship between the MoCA and brain volume (Gupta et al., 2015; Paul et al., 2011) and neither of these studies looked specifically at MTL cortical subregions or hippocampal subfields. Our findings show that reduced aLERC volumes, and to a lesser extent, reduced CA1 and PRC volumes, precede subjective memory complaints in community-dwelling individuals, and further support the use of the MoCA as a predictive measure for AD (Julayanont et al., 2014; Nasreddine et al., 2005).

Recent work examining the relationship between global neuroimaging measurements and MoCA score reported significant associations between overall gray matter volume and CSF with cognitive performance (Gupta et al., 2015). In the current study, however, global neuroimaging measurements did not demonstrate significant group differences.

It is important to note that the nomenclature used to describe the regions of the anterior MTL cortex is quite variable in the extant literature, and we will note that the area originally described by Braak and Braak (1991) as the transentorhinal cortex has been referred to as both lateral ERC (e.g., Khan et al., 2014) and medial PRC (e.g., Wolk et al., 2016). However, Braak and Braak defined the transentorhinal region as a separate transition region that is neuroanatomically distinct region of both ERC and PRC, and care should be taken when describing these regions. While there is currently little consensus among neuroanatomists regarding a definitive characterization of the ERC subregions (Yassa, 2014), this

work provides evidence that parcellation of the ERC into its anterolateral and posteromedial subregions provides a useful characterization of the MTL regions affected by cognitive decline. We are unaware of data on the anterior-posterior distribution of the transentorhinal cortex; however, the aLERC definition used in the current manuscript is largely overlapping with the visual depiction of the transentorhinal region provided by Braak and Braak (1991).

In conclusion, this is the first study to show reduced aLERC volumes in ostensibly cognitively healthy individuals who scored poorly on the MoCA, suggestive of AD-related cognitive decline, in the absence of any group differences in global brain volume or WMH. Importantly, the aLERC is the brain region in which AD pathology is believed to originate (Yassa, 2014), and the reductions observed here may reflect early AD pathology. This research reveals a potentially sensitive imaging biomarker of pathologic aging, and provides a neural target for early screening, evaluation of disease progression, and intervention efficacy.

Disclosure statement

The authors have no actual or potential conflicts of interest.

Acknowledgements

This work was supported by grants from the Canadian Institutes of Health Research (CIHR) to MDB (grant number MOP-115148) and JDR (grant number MOP-126003). MDB and JDR are supported by Canada Research Chairs. MDB is also supported by a Scholar Award from the James S McDonnell Foundation. L-KY is supported by a Natural Sciences and Engineering Research Council (NSERC) Canadian Graduate Scholarship. We would like to thank Dr Nicole D. Anderson, a trained neuropsychologist, who provided her clinical judgment regarding the presence of possible objective cognitive memory impairments in our at-risk group.

Appendix A. Supplementary data

Supplementary data associated with this article can be found, in the online version, at <http://dx.doi.org/10.1016/j.neurobiolaging.2017.04.025>.

References

- Adachi, M., Kawakatsu, S., Hosoya, T., Otani, K., Honma, T., Shibata, A., Sugai, Y., 2003. Morphology of the inner structure of the hippocampal formation in Alzheimer disease. *Am. J. Neuroradiol.* 24, 1575–1581.
- Albert, M.S., DeKosky, S.T., Dickson, D., Dubois, B., Feldman, H.H., Fox, N.C., Gamst, A., Holtzman, D.M., Jagust, W.J., Petersen, R.C., Snyder, P.J., Carrillo, M.C., Thies, B., Phelps, C.H., 2011. The diagnosis of mild cognitive impairment due to Alzheimer's disease: recommendations from the National Institute on Aging-Alzheimer's Association workgroups on diagnostic guidelines for Alzheimer's disease. *Alzheimers Dement* 7, 270–279.
- Amaral, D.G., Insausti, R., 1990. The hippocampal formation. In: Paxinos, G. (Ed.), *The Human Nervous System*. Academic Press, San Diego, CA.
- Augustinack, J.C., Huber, K.E., Postelnicu, G.M., Kakunoori, S., Wang, R., van der Kouwe, A.J.W., Wald, L.L., Stein, T.D., Frosch, M.P., Fischl, B., 2012. Entorhinal verucrae geometry is coincident and correlates with Alzheimer's lesions: a combined neuropathology and high-resolution ex vivo MRI analysis. *Acta Neuropathol.* 123, 85–96.
- Bobinski, M., de Leon, M.J., Convit, A., De Santi, S., Wegiel, J., Tarshish, C.Y., Saint Louis, L.A., Wisniewski, H.M., 1999. MRI of entorhinal cortex in mild Alzheimer's disease. *Lancet* 353, 38–40.
- Braak, H., Braak, E., 1991. Neuropathological staging of Alzheimer-related changes. *Acta Neuropathol.* 82, 239–259.
- Braak, H., Braak, E., 1992. The human entorhinal cortex: normal morphology and lamina-specific pathology in various diseases. *Neurosci. Res.* 15, 6–31.
- Brickman, A.M., Zahodne, L.B., Guzman, V.A., Narkhede, A., Meier, I.B., Griffith, E.Y., Provenzano, F.A., Schupf, N., Manly, J.J., Stern, Y., Luchsinger, J.A., Mayeux, R., 2015. Reconsidering harbingers of dementia: progression of parietal lobe white matter hyperintensities predicts Alzheimer's disease incidence. *Neurobiol. Aging* 36, 27–32.

- Buckner, R.L., Head, D., Parker, J., Fotenos, A.F., Marcus, D., Morris, J.C., Snyder, A.Z., 2004. A unified approach for morphometric and functional data analysis in young, old, and demented adults using automated atlas-based head size normalization: reliability and validation against manual measurement of total intracranial volume. *Neuroimage* 23, 724–738.
- Chételat, G., Fouquet, M., Kalpouzos, G., Degenhien, I., De la Sayette, V., Viader, F., Mézenge, F., Landeau, B., Baron, J.C., Eustache, F., Desgranges, B., 2008. Three-dimensional surface mapping of hippocampal atrophy progression from MCI to AD and over normal aging as assessed using voxel-based morphometry. *Neuropsychologia* 46, 1721–1731.
- Damian, A.M., Jacobson, S.A., Hentz, J.G., Belden, C.M., Shill, H.A., Sabbagh, M.N., Caviness, J.N., Adler, C.H., 2011. The Montreal cognitive assessment and the mini-mental state examination as screening instruments for cognitive impairment: Item analyses and threshold scores. *Dement. Geriatr. Cogn. Disord.* 31Da, 126–131.
- D'Angelo, M.C., Smith, V.M., Kacolija, A., Zhang, F., Binns, M.A., Barense, M.D., Ryan, J.D., 2016. The effectiveness of unitization in mitigating age-related relational learning impairments depends on existing cognitive status. *Aging Neuropsychol. Cogn.* 5585, 1–24.
- de Flores, R., La Joie, R., Landeau, B., Perrotin, A., Mézenge, F., de La Sayette, V., Eustache, F., Desgranges, B., Chételat, G., 2015. Effects of age and Alzheimer's disease on hippocampal subfields: Comparison between manual and freesurfer volumetry. *Hum. Brain Mapp.* 36, 463–474.
- Dice, L.R., 1945. Measures of the amount of ecologic association between species. *Ecology* 26, 297–302.
- Ding, S.-L., Van Hoesen, G.W., 2015. Organization and detailed parcellation of human hippocampal head and body regions based on a combined analysis of Cyto and chemoarchitecture. *J. Comp. Neurol.* 523, 2233–2253.
- Du, A.T., Schuff, N., Zhu, X.P., Jagust, W.J., Miller, B.L., Reed, B.R., Kramer, J.H., Mungas, D., Yaffe, K., Chui, H.C., Weiner, M.W., 2003. Atrophy rates of entorhinal cortex in AD and normal aging. *Neurology* 60, 481–486.
- Du, A.T., Schuff, N., Amend, D., Laakso, M.P., Hsu, Y.Y., Jagust, W.J., Yave, K., Kramer, J.H., Reed, B., Norman, D., Chui, H.C., Weiner, M.W., Street, C., 2001. Magnetic resonance imaging of the entorhinal cortex and hippocampus in mild cognitive impairment and Alzheimer's disease. *J. Neurol.* 71, 441–447.
- Duvernoy, H.M., 2005. *The Human Hippocampus: Unctional Anatomy, Vascularization, and Serial Sections With MRI*. Springer, New York.
- Fastenau, P.S., Denburg, N.L., Hufford, B.J., Fastenau, P.S., Denburg, N.L., Adult, B.J.H., Fastenau, P.S., Denburg, N.L., Hufford, B.J., 1999. Adult norms for the Rey-Osterrieth complex figure test and for supplemental recognition and matching trials from the extended complex figure test adult norms for the Rey-Osterrieth complex figure test and for supplemental recognition and matching trials. *Clin. Neuropsychol.* 13, 30–47.
- Fennema-Notestine, C., Hagler, D.J., McEvoy, L.K., Fleisher, A.S., Wu, E.H., Karow, D.S., Dale, A.M., 2009. Structural MRI biomarkers for preclinical and mild Alzheimer's disease. *Hum. Brain Mapp.* 30, 3238–3253.
- Fischl, B., Salat, D.H., Busa, E., Albert, M., Dieterich, M., Haselgrove, C., Van Der Kouwe, A., Killiany, R., Kennedy, D., Klaveness, S., Montillo, A., Makris, N., Rosen, B., Dale, A.M., 2002. Whole brain Segmentation: Neurotechnique automated labeling of neuroanatomical structures in the human brain. *Neuron* 33, 341–355.
- Fjell, A.M., Westlye, L.T., Grydeland, H., Amlien, I., Espeseth, T., Reinvang, I., Raz, N., Dale, A.M., Walhovd, K.B., 2014. Accelerating cortical thinning: unique to dementia or universal in aging? *Cereb. Cortex* 24, 919–934.
- Fox, N.C., Warrington, E.K., Freeborough, P.A., Hartikainen, P., Kennedy, A.M., 1996. Presymptomatic hippocampal atrophy in Alzheimer's disease: a longitudinal MRI study. *Brain* 119, 2001–2007.
- Fujishima, M., Maikusa, N., Nakamura, K., Nakatsuka, M., Matsuda, H., Meguro, K., 2014. Mild cognitive impairment, poor episodic memory, and late-life depression are associated with cerebral cortical thinning and increased white matter hyperintensities. *Front. Aging Neurosci.* 6, 306.
- Gerardin, E., Chételat, G., Chupin, M., Cuingnet, R., Desgranges, B., 2009. NeuroImage Multidimensional classification of hippocampal shape features discriminates Alzheimer's disease and mild cognitive impairment from normal aging. *Neuroimage* 47, 1476–1486.
- Gilewski, M.J., Zelinsky, E.M., Schaie, K.W., 1990. The memory functioning questionnaire for assessment of memory complaints in adulthood and old age. *Psychol. Aging* 5, 482–490.
- Gómez-Isola, T., Price, J.L., McKeel, D.W., Morris, J.C., Growdon, J.H., Hyman, B.T., 1996. Profound loss of layer II entorhinal cortex neurons occurs in very mild Alzheimer's disease. *J. Neurosci.* 16, 4491–4500.
- Gupta, M., King, K.S., Srinivasa, R., Weiner, M.F., Hulse, K., Ayers, C.R., Whittemore, A., Mccoll, R.W., Rossetti, H.C., Peshock, R.M., 2015. Association of 3.0-t brain magnetic resonance imaging biomarkers with cognitive function in the Dallas Heart study. *JAMA Neurol.* 72, 170–175.
- Harrison, T.M., Mahmood, Z., Lau, E.P., Karacozoff, A.M., Burggren, A.C., Small, G.W., Bookheimer, S.Y., 2016. An Alzheimer's disease genetic risk score predicts longitudinal thinning of hippocampal complex subregions in healthy older adults. *eNeuro* 3.
- IBM Corp, IBM SPSS Statistics for Windows, Version 23.0, Released 2014, IBM Corp; Armonk, NY.
- Iglesias, J.E., Augustinack, J.C., Nguyen, K., Player, C.M., Player, A., Wright, M., Roy, N., Frosch, M.P., McKee, A.C., Wald, L.L., Fischl, B., Van Leemput, K., 2015. A computational atlas of the hippocampal formation using ex vivo, ultra-high resolution MRI: Application to adaptive segmentation of in vivo MRI. *Neuroimage* 115, 117–137.
- Insausti, R., Juottonen, K., Soininen, H., Insausti, A.M., Partanen, K., Vainio, P., Laakso, M.P., Pitkä, A., 1998. MR volumetric analysis of the human entorhinal, perirhinal, and temporopolar cortices. *Am. J. Neuroradiol.* 19, 659–671.
- Jack, C.R., Holtzman, D.M., 2013. Biomarker modeling of Alzheimer's disease. *Neuron* 80, 1347–1358.
- Jack, C.R., Knopman, D.S., Jagust, W.J., Petersen, R.C., Weiner, M.W., Aisen, P.S., Shaw, L.M., Vemuri, P., Wiste, H.J., Weigand, S.D., Lesnick, T.G., Pankratz, V.S., Donohue, M.C., Trojanowski, J.Q., 2013. Update on hypothetical model of Alzheimer's disease biomarkers. *Lancet Neurol.* 12, 207–216.
- Jack, C.R., Knopman, D.S., Jagust, W.J., Shaw, L.M., Aisen, P.S., Weiner, W., Petersen, R.C., Trojanowski, J.Q., 2010. Hypothetical model of dynamic biomarkers of the Alzheimer's pathological cascade. *Lancet Neurol.* 9, 1–20.
- Julayanont, P., Brousseau, M., Chertkow, H., Phillips, N., Nasreddine, Z.S., 2014. Montreal cognitive assessment memory index score (MoCA-MIS) as a predictor of conversion from mild cognitive impairment to Alzheimer's disease. *J. Am. Geriatr. Soc.* 62, 679–684.
- Juottonen, K., Laakso, M.P., Insausti, R., Lehtovirta, M., Pitkänen, A., Partanen, K., Soininen, H., 1998. Volumes of the entorhinal and perirhinal cortices in Alzheimer's disease. *Neurobiol. Aging* 19, 15–22.
- Kerchner, G.A., Bernstein, J.D., Fenesy, M.C., Deutsch, G.K., Saranathan, M., Zeineh, M.M., Rutt, B.K., 2013. Shared vulnerability of two synaptically-connected medial temporal lobe areas to age and cognitive decline: a seven tesla magnetic resonance imaging study. *J. Neurosci.* 33, 16666–16672.
- Kerchner, G.A., Deutsch, G.K., Zeineh, M., Dougherty, R.F., Saranathan, M., Rutt, B.K., 2012. Hippocampal CA1 apical neuropil atrophy and memory performance in Alzheimer's disease. *Neuroimage* 63, 194–202.
- Kerchner, G.A., Hess, C.P., Hammond-Rosenbluth, K.E., Xu, D., Rabinovici, G.D., Kelley, D.A.C., Vigneron, D.B., Nelson, S.J., Miller, B.L., 2010. Hippocampal CA1 apical neuropil atrophy in mild Alzheimer disease visualized with 7-T MRI. *Neurology* 75, 1381–1387.
- Khan, U.A., Liu, L., Provenzano, F.A., Berman, D.E., Profaci, C.P., Sloan, R., Mayeux, R., Duff, K.E., Small, S.A., 2014. Molecular drivers and cortical spread of lateral entorhinal cortex dysfunction in preclinical Alzheimer's disease. *Nat. Neurosci.* 17, 304–311.
- Killiany, R.J., Hyman, B.T., Moss, M.B., Kikinis, R., Jolesz, F., Tanzi, R., Jones, K., Albert, M.S., 2002. MRI measures of entorhinal cortex vs hippocampus in preclinical AD. *Neurology* 58, 1188–1196.
- Kivisaari, S.L., Probst, A., Taylor, K.I., 2013. The perirhinal, entorhinal, and parahippocampal cortices and Hippocampus: an overview of functional anatomy and protocol for their segmentation in MR images. In: Ulmer, S., Jansen, O. (Eds.), *fMRI: Basics and Clinical Applications*. Springer Berlin Heidelberg, Berlin, Heidelberg, pp. 239–267.
- Krumm, S., Kivisaari, S.L., Probst, A., Monsch, A.U., Reinhardt, J., Ulmer, S., Stippich, C., Kressig, R.W., Taylor, K.I., 2016. Cortical thinning of parahippocampal subregions in very early Alzheimer's disease. *Neurobiol. Aging* 38, 188–196.
- La Joie, R., Perrotin, A., de La Sayette, V., Egret, S., Doeuvre, L., Belliard, S., Eustache, F., Desgranges, B., Chételat, G., 2013. Hippocampal subfield volumetry in mild cognitive impairment, Alzheimer's disease and semantic dementia. *Neuroimage Clin.* 3, 155–162.
- Maass, A., Berron, D., Libby, L.A., Ranganath, C., Düzel, E., 2015. Functional subregions of the human entorhinal cortex. *Elife* 4, 1–20.
- Markwick, A., Zamboni, G., de Jager, C.A., 2012. Profiles of cognitive subtest impairment in the Montreal cognitive assessment (MoCA) in a research cohort with normal mini-mental state examination (MMSE) scores. *J. Clin. Exp. Neuropsychol.* 34, 750–757.
- Mcdonald, C.R., Mcevoy, L.K., Gharapetian, L., Brewer, J.B., Dale, A.M., 2009. Regional rates of neocortical atrophy from normal aging to early Alzheimer disease. *Neurology* 73, 457–465.
- Morgen, K., Schneider, M., Frölich, L., Tost, H., Plichta, M.M., Kölsch, H., Rakebrandt, F., Rienhoff, O., Jessen, F., Peters, O., Jahn, H., Luckhaus, C., Hüll, M., Gertz, H., Schröder, J., Hampel, H., Teipel, S.J., Pantel, J., Heuser, I., Wiltfang, J., Rütger, E., Kornhuber, J., Maier, W., 2015. Apolipoprotein E-dependent load of white matter hyperintensities in Alzheimer's disease: a voxel-based lesion mapping study. *Alzheimers Res Ther.* 7, 27.
- Mueller, S.G., Schuff, N., Yaffe, K., Madison, C., Miller, B., Weiner, M.W., 2010. Hippocampal atrophy patterns in mild cognitive impairment and Alzheimer's disease. *Hum. Brain Mapp.* 31, 1339–1347.
- Mueller, S.G., Stables, L., Du, A.T., Schuff, N., Truran, D., Cashdollar, N., Weiner, M.W., 2007. Measurement of hippocampal subfields and age-related changes with high resolution MRI at 4T. *Neurobiol. Aging* 28, 719–726.
- Mueller, S.G., Weiner, M.W., 2009. Selective effect of age, apo e4, and Alzheimer's disease on hippocampal subfields. *Hippocampus* 19, 558–564.
- Nasreddine, Z.S., Phillips, N.A., Bedirian, V., Charbonneau, S., Whitehead, V., Collin, I., Cummings, J.L., Chertkow, H., 2005. The Montreal Cognitive Assessment, MoCA: a brief screening tool for mild cognitive impairment. *J. Am. Geriatr. Soc.* 53, 695–699.
- Newsome, R.N., Duarte, A., Barense, M.D., 2012. Reducing perceptual interference improves visual discrimination in mild cognitive impairment: Implications for a model of perirhinal cortex function. *Hippocampus* 22, 1990–1999.
- Newsome, R.N., Pun, C., Smith, V.M., Ferber, S., Barense, M.D., 2013. Neural correlates of cognitive decline in older adults at-risk for developing MCI: evidence from the CDA and P300. *Cogn. Neurosci.* 4, 152–162.
- Olsen, R.K., Nichols, E.A., Chen, J., Hunt, J.F., Glover, G.H., Gabrieli, J.D.E., Wagner, A.D., 2009. Performance-related sustained and anticipatory activity in

- human medial temporal lobe during delayed match-to-sample. *J. Neurosci.* 29, 11880–11890.
- Olsen, R.K., Palombo, D.J., Rabin, J.S., Levine, B., Ryan, J.D., Rosenbaum, R.S., 2013. Volumetric analysis of medial temporal lobe subregions in developmental amnesia using high-resolution magnetic resonance imaging. *Hippocampus* 23, 855–860.
- Osterrieth, P.A., 1944. The test of copying a complex figure: a contribution to the study of perception and memory. *Arch. Psychol. (Geneve)* 30, 286–356.
- Palombo, D.J., Amaral, R.S.C., Olsen, R.K., Müller, D.J., Todd, R.M., Anderson, A.K., Levine, B., 2013. KIBRA polymorphism is associated with individual differences in hippocampal subregions: evidence from anatomical segmentation using high-resolution MRI. *J. Neurosci.* 33, 13088–13093.
- Paul, R., Lane, E.M., Tate, D.F., Heaps, J., Romo, D.M., Akbudak, E., Niehoff, J., Conturo, T.E., 2011. Neuroimaging signatures and cognitive correlates of the Montreal cognitive assessment screen in a nonclinical elderly sample. *Arch. Clin. Neuropsychol.* 26, 454–460.
- Pennanen, C., Kivipelto, M., Tuomainen, S., Hartikainen, P., Hänninen, T., Laakso, M.P., Hallikainen, M., Vanhanen, M., Nissinen, A., Helkala, E.-L., Vainio, P., Vanninen, R., Partanen, K., Soininen, H., 2004. Hippocampus and entorhinal cortex in mild cognitive impairment and early AD. *Neurobiol. Aging* 25, 303–310.
- Petersen, R.C., 2004. Mild cognitive impairment as a clinical entity and treatment target. *J. Intern. Med.* 256, 183–194.
- Pluta, J., Yushkevich, P.A., Das, S., Wolk, D., 2012. In vivo analysis of hippocampal subfield atrophy in mild cognitive impairment via semi-automatic segmentation of T2-weighted MRI. *J. Alzheimer's Dis.* 31, 85–99.
- Poppenk, J., Evensmoen, H.R., Moscovitch, M., Nadel, L., 2013. Long-axis specialization of the human hippocampus. *Trends Cogn. Sci.* 17, 230–240.
- Pruessner, J.C., Köhler, S., Crane, J., Lord, C., Byrne, A., Kabani, N., Collins, D.L., Evans, A.C., 2002. Entorhinal and parahippocampal cortex from high-resolution MR Images: considering the variability of the collateral sulcus. *Cereb. Cortex* 12, 1342–1353.
- Reitan, R.M., Wolfson, D., 1985. The Halstead-Reitan Neuropsychological Test Battery: Theory and clinical interpretation. *Reitan Neuropsychology*.
- Scahill, R.L., Schott, J.M., Stevens, J.M., Rossor, M.N., Fox, N.C., 2002. Mapping the evolution of regional atrophy in Alzheimer's disease: Unbiased analysis of fluid-registered serial MRI. *Proc. Natl. Acad. Sci.* 99, 1–5.
- Schmidt, P., Gaser, C., Arsic, M., Buck, D., F?rschler, A., Berthele, A., Hoshi, M., Ilg, R., Schmid, V.J., Zimmer, C., Hemmer, B., M?hlau, M., 2012. An automated tool for detection of FLAIR-hyperintense white-matter lesions in Multiple Sclerosis. *Neuroimage* 59, 3774–3783.
- Shrout, P.E., Fleiss, J.L., 1979. Intraclass correlations: uses in assessing rater reliability. *Psychol Bull* 86, 420–428.
- Sperling, R.A., Aisen, P.S., Beckett, L.A., Bennett, D.A., Craft, S., Fagan, A.M., Iwatsubo, T., Jack, C.R., Kaye, J., Montine, T.J., Park, D.C., Reiman, E.M., Rowe, C.C., Siemers, E., Stern, Y., Yaffe, K., Carrillo, M.C., Thies, B., Morrison-Bogorad, M., Wagster, M.V., Phelps, C.H., 2011. Toward defining the preclinical stages of Alzheimer's disease: Recommendations from the National Institute on Aging-Alzheimer's Association workgroups on diagnostic guidelines for Alzheimer's disease. *Alzheimer's Dement* 7, 280–292.
- Tang, X., Holland, D., Dale, A.M., Younes, L., Miller, M.I., 2014. Shape abnormalities of subcortical and ventricular structures in mild cognitive impairment and Alzheimer's disease: detecting, quantifying, and predicting. *Hum. Brain Mapp.* 35, 3701–3725.
- Thompson, P.M., Hayashi, K.M., de Zubicaray, G., Janke, A.L., Rose, S.E., Semple, J., Herman, D., Hong, M.S., Dittmer, S.S., Doddrell, D.M., Toga, A.W., 2003. Dynamics of gray matter loss in Alzheimer's disease. *J. Neurosci.* 23, 994–1005.
- Warrington, E.K., James, M., 1991. A new test of object decision: 2D silhouettes featuring a minimal view. *Cortex* 27, 377–383.
- Wechsler, D., 1999. *Manual for the Wechsler Abbreviated Intelligence Scale (WASI)*. The Psychological Corporation, San Antonio.
- Wechsler, D., 2009. *Wechsler Memory Scale-(WMS-iv)*. The Psychological Corporation, New York.
- Wechsler, D., Coalson, D., Raiford, S., 2008. *WASI-iv: Wechsler Adult Intelligence Scale*. Pearson, San Antonio, San Antonio.
- Whitwell, J.L., Przybelski, S.A., Weigand, S.D., Knopman, D.S., Boeve, B.F., Petersen, R.C., Jack, C.R., 2007. 3D maps from multiple MRI illustrate changing atrophy patterns as subjects progress from mild cognitive impairment to Alzheimer's disease. *Brain* 130, 1777–1786.
- Wisse, L.E.M., Biessels, G.J., Heringa, S.M., Kuijf, H.J., Koek, D.H.L., Luijten, P.R., Geerlings, M.I., 2014. Hippocampal subfield volumes at 7T in early Alzheimer's disease and normal aging. *Neurobiol. Aging* 35, 2039–2045.
- Wisse, L.E.M., Gerritsen, L., Zwanenburg, J.J.M., Kuijf, H.J., Luijten, P.R., Biessels, G.J., Geerlings, M.I., 2012. Subfields of the hippocampal formation at 7 T MRI: in vivo volumetric assessment. *Neuroimage* 61, 1043–1049.
- Wolk, D.A., Das, S.R., Mueller, S.G., Weiner, M.W., Yushkevich, P.A., 2016. Medial temporal lobe subregional morphometry using high resolution MRI in Alzheimer's Disease. *Neurobiol. Aging* 1, 1–10.
- Yassa, M.A., 2014. Ground zero in Alzheimer's disease. *Nat. Neurosci.* 17, 146–147.
- Yassa, M.A., Muftuler, L.T., Stark, C.E.L., 2010a. Ultrahigh-resolution microstructural diffusion tensor imaging reveals perforant path degradation in aged humans in vivo. *Proc. Natl. Acad. Sci. U. S. A.* 107, 12687–12691.
- Yassa, M.A., Stark, S.M., Bakker, A., Albert, M.S., Gallagher, M., Stark, C.E.L., 2010b. High-resolution structural and functional MRI of hippocampal CA3 and dentate gyrus in patients with amnesic Mild Cognitive Impairment. *Neuroimage* 51, 1242–1252.
- Yeung, L.-K., Ryan, J.D., Cowell, R.A., Barense, M.D., 2013. Recognition memory impairments caused by false recognition of novel objects. *J. Exp. Psychol. Gen.* 142, 1384–1397.
- Yushkevich, P.A., Amaral, R.S.C., Augustinack, J.C., Bender, A.R., Bernstein, J.D., Boccardi, M., Bocchetta, M., Burggren, A.C., Carr, V.a., Chakravarty, M.M., Chételat, G., Daugherty, A.M., Davachi, L., Ding, S.-L., Ekstrom, A., Geerlings, M.I., Hassan, A., Huang, Y., Iglesias, J.E., La Joie, R., Kerchner, G.A., LaRocque, K.F., Libby, L.A., Malykhin, N., Mueller, S.G., Olsen, R.K., Palombo, D.J., Parekh, M.B., Pluta, J.B., Preston, A.R., Pruessner, J.C., Ranganath, C., Raz, N., Schlichting, M.L., Schoemaker, D., Singh, S., Stark, C.E.L., Suthana, N., Tompariy, A., Turowski, M.M., Van Leemput, K., Wagner, A.D., Wang, L., Winterburn, J.L., Wisse, L.E.M., Yassa, M.A., Zeineh, M.M., 2015a. Quantitative Comparison of 21 Protocols for Labeling Hippocampal Subfields and Parahippocampal Subregions in in Vivo MRI: Towards a harmonized segmentation protocol. *Neuroimage* 111, 526–541.
- Yushkevich, P.A., Pluta, J.B., Wang, H., Xie, L., Ding, S.-L., Gertje, E.C., Mancuso, L., Klödt, D., Das, S.R., Wolk, D.A., 2015b. Automated volumetry and regional thickness analysis of hippocampal subfields and medial temporal cortical structures in mild cognitive impairment. *Hum. Brain Mapp.* 36, 258–287.